

DEKA Introduces New Options to Treat Scars in Asian Skin Types



Paolo Bonan, M.D.
Professor of Dermatology
University of Florence
Italy

“In my experience, treatments with the SmartXide² DOT RF can achieve good aesthetic outcomes in patients with atrophic or hypertrophic scars, and improve the cosmesis of these lesions.”



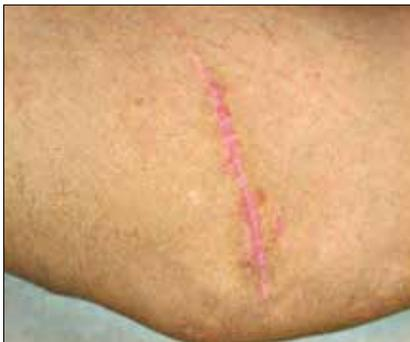

Scar before treatment



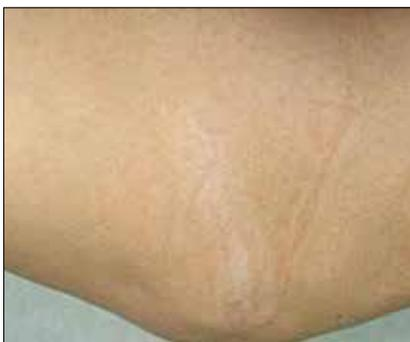

Scar after SmartXide² DOT RF treatment
Photos courtesy of DEKA

By Ilya Petrou, M.D., Contributing Editor

From a therapeutic stand point, scars in Asian skin types have always represented a big obstacle due to the high risk of inducing post-inflammatory hyperpigmentation (PIH). As well, in the hypertrophic phase, some scars are often averse to the majority of treatments, causing only complications and / or short-term results at best. However, treatment with the SmartXide² DOT RF laser system from DEKA (Calenzano, Florence, Italy) can produce noticeable cosmetic improvement of scars, offering renewed hope for these aesthetic patients.

As a multi-purpose laser system, SmartXide² is proving effective for numerous cosmetic and medical indications across different specialties. Its multidisciplinary and multifunctional features represent an evolution of CO₂ and diode laser technology. Featuring DEKA's novel Pulse Shape Design (PSD®) technology, the SmartXide² DOT RF allows selectable pulse shape, specific for the application and indication, optimizing treatment by providing increased patient comfort, erythema control and minimal downtime.

According to Paolo Bonan, M.D., professor of Dermatology at the University of Florence, Italy, atrophic facial acne scarring is one of the most common problems in patients with inflammatory acne in Asia. “In my experience, treatments with the SmartXide² DOT RF can achieve good aesthetic outcomes in patients with atrophic or hypertrophic scars, and improve the cosmesis of these lesions.”

“Selectable ablation pulse shapes offer a great advantage,” said Dr. Bonan. “We found that the High Pulse (HP) of SmartXide² DOT RF fractional CO₂

played an important role in treating the spectrum of scars for Asian patients. In addition, post treatment management is very easy for patients now.”

“The high tolerability of the pulse, the low thermal damage induced and the simultaneous bi-polar radiofrequency stimulation puts SmartXide² DOT RF in a higher plane versus other CO₂ systems, allowing us to avoid the risk of scars and dyschromias, and achieve the maximum result with the least effort, ensuring patient comfort,” Dr. Bonan explained.

“For the majority of acne scars, PIH is a real risk. These scars need to be eliminated from the very deep dermis,” Dr. Bonan continued. “The HP on SmartXide² DOT RF starts a biostimulating process that initiates the growth of new collagen over six months, resulting in a rejuvenated appearance of the epidermis. In some cases of hypertrophic and keloid scarring, I have found it very useful to combine intralesional triamcinolone and fluorouracil with a pulsed-dye laser.”

“A synergistic approach is the best way to treat complicated pathologies in Asian skin types,” said Dr. Bonan. “In clinical studies SmartXide² micro-ablative fractional CO₂ revealed improvement of 65% to 100%, with very low occurrence of either post-op crusting or erythema. For the very few cases in which PIH occurred, it was reduced with regular use of tretinoin, hydroquinone and desonide cream, both pre- and post-operatively, along with use of a broad spectrum sunscreen after treatments. This data confirms that we can effectively treat a wide-range of indications with SmartXide² DOT RF,” Dr. Bonan concluded.